



PRESENTING CLINICAL SIGNS

History: Lethargy, decreased appetite, labored breathing. Receiving prednisone, furosemide, and doxycycline.

DATE

11/22/22

ECHOCARDIOGRAPHIC FINDINGS

2D, M-mode, and Doppler study.

PERFORMED BY:

Rebekah Jakum

INTERPRETED BY

Keith Blass, DVM,
MS, DACVIM
(Cardiology)

Left atrial size is normal. The mitral valve is normal. Left ventricular dimensions are normal. Left ventricular systolic function is normal. The aorta and aortic valve are normal. Right atrial and right ventricular dimensions are normal. The tricuspid valve is normal. The pulmonary artery and pulmonic valve are normal. No shunting lesions are visualized. No pericardial effusion or cardiac masses are seen.

PATIENT

Annie Wise

LA - 37.4 mm
LVIDd - 36.6 mm
LVIDs - 26.3 mm
FS - 28%
RA - 22.8 mm
LVOT - 1.38 m/s
RVOT - 1.38 m/s

ASSESSMENT/RECOMMENDATIONS

SPECIES

Canine

Normal echocardiogram

This examination demonstrates no evidence of structural heart disease. As such, no reason for Annie's presenting clinical signs is appreciated in the image set, and no evidence of cardiogenic pulmonary edema or pleural effusion is appreciated in her radiographs.

BREED

Spaniel Mix

No therapy is recommended based on this exam.

A recheck echocardiogram is recommended if new physical exam and/or clinical abnormalities suggestive of cardiac dysfunction develop.

SEX

FS

AGE

4 y

WEIGHT

53 lb

HOSPITAL NAME

Lehighon AH

REFERRING VET

Dr. Mriss



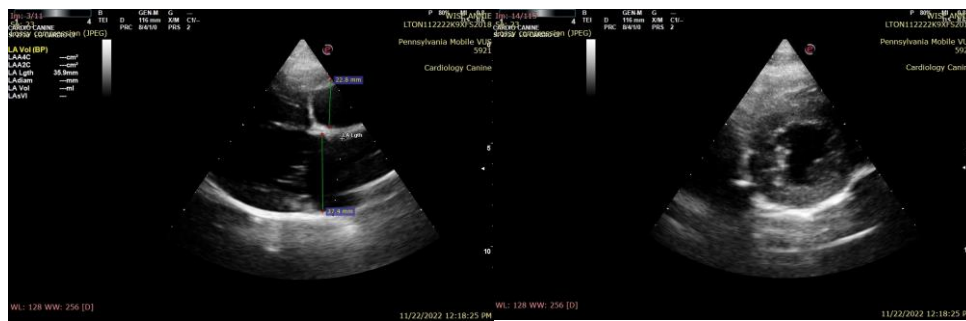

The information and recommendations provided are based on the images presented by the referring veterinarian. No evaluation can be communicated regarding pathology that was not visible in the image/video clips provided.

Thank you for this referral. If the clinical or image interpretation does not parallel your findings or if I can be of any further assistance please contact me.



DATE Keith Blass, DVM, MS, DACVIM (Cardiology)
KeithBlass@gmail.com
631-804-5754

11/22/22

PERFORMED BY:

Rebekah Jakum

INTERPRETED BY

Keith Blass, DVM,
MS, DACVIM
(Cardiology)

PATIENT

Annie Wise

SPECIES

Canine

BREED

Spaniel Mix

SEX

FS

AGE

4 y

WEIGHT

53 lb

HOSPITAL NAME

Leighton AH

REFERRING VET

Dr. Mriss